

CASE CONTEST: WOUND

Spring Hill Vet

Species and Breed	3 year old, Lop rabbit
Presentation	Presented with Large necrotic scab on lateral aspect left pinna with purulent discharge;
Approximate Size of Area Treated (in cm ²)	77cm ²
Total Energy Delivered (= Power x Time)	Treated with 387 J total (5J/cm ²) each session
Frequency of Treatment	Under anesthesia the necrotic tissue was removed and thick purulent discharge debrided. Decreasing total dose as wound size shrank

Spring Hill Vet, Carpentersville, IL



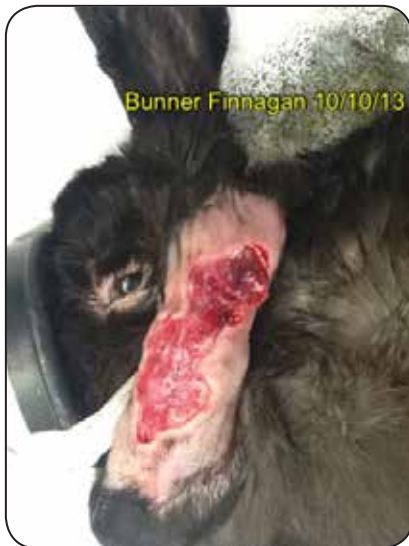

Day 1



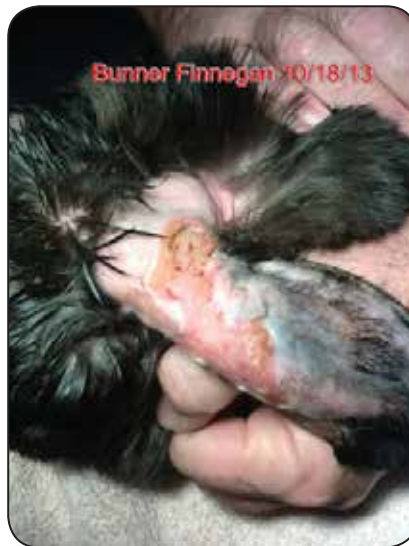

Day 8



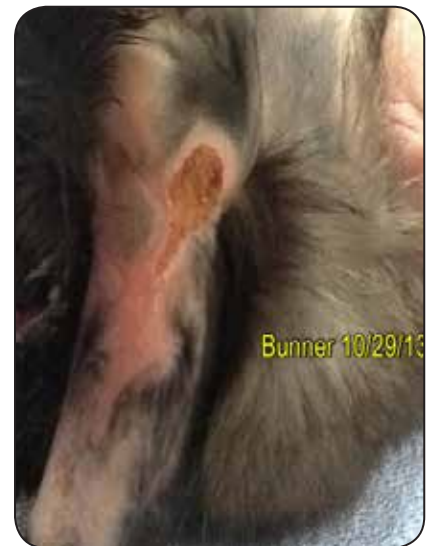

Day 19



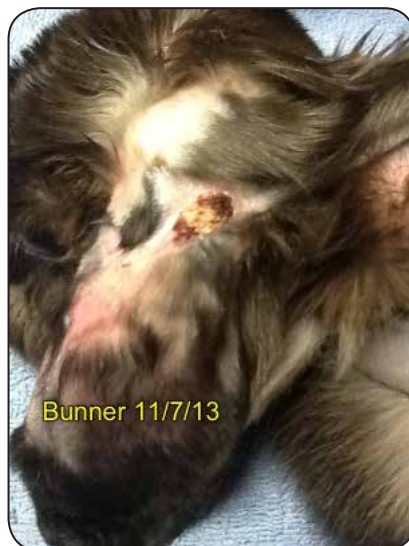

Day 28